Thoracic Medicine

Volume 39 • Number 3 • September 2024

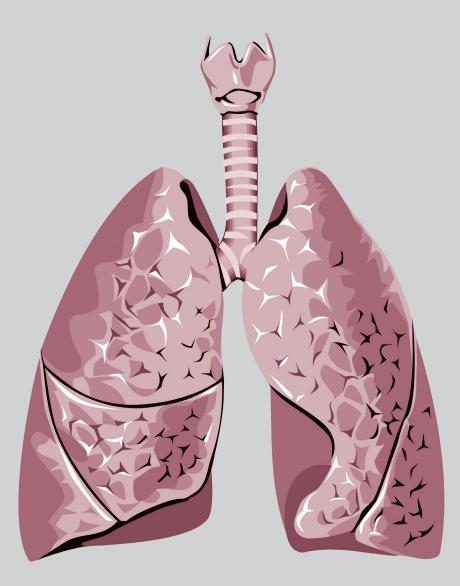

The Official Journal of



Taiwan Society of Pulmonary and Critical Care Medicine



Taiwan Society for Respiratory Therapy



Taiwan Society of Sleep Medicine



Taiwan Society of Tuberculosis and Lung Diseases

Thoracic Medicine

The Official Journal of Taiwan Society of Pulmonary and Critical Care Medicine Taiwan Society for Respiratory Therapy Taiwan Society of Sleep Medicine Taiwan Society of Tuberculosis and Lung Diseases

Publisher

Yuh-Min Chen, M.D., Ph.D., President Taiwan Society of Pulmonary and Critical Care Medicine

Chia-Chen Chu, Ph.D., RRT, FAARC President Taiwan Society for Respiratory Therapy

Jann-Yuan Wang M.D., Ph.D., President Taiwan Society of Tuberculosis and Lung Diseases

Kun-Ta Chou, M.D., President Taiwan Society of Sleep Medicine

Editor-in-Chief

Kang-Yun Lee, M.D., Ph.D., Professor Taipei Medical University-Shuang Ho Hospital, Taiwan

Deputy Editors-in-Chief

Po-Chun Lo, M.D., Department of Internal Medicine, Taoyuan General Hospital, Ministry of Health and Welfare, Taoyuan, Taiwan

Editorial Board

Section of Pulmonary and Critical Care Medicine Jin-Yuan Shih, M.D., Professor National Taiwan University Hospital, Taiwan Gee-Chen Chang, M.D., Professor Chung Shan Medical University Hospital, Taiwan Jann-Yuan Wang M.D., Ph.D., Professor National Taiwan University Hospital, Taiwan Kuang-Yao Yang, M.D., Ph.D., Professor Taipei Veterans General Hospital, Taiwan Chi-Li Chung, M.D., Ph.D., Associate Professor Taipei Medical University Hospital, Taiwan Chien-Chung Lin, M.D., Ph.D.,

Professor Department of Internal Medicine, College of medicine, National Cheng Kung University, Taiwan Section of Respiratory Therapy

Hui-Ling Lin, Ph.D. RRT, RN, FAARC, Professor Chang Gung University, Taiwan I- Chun Chuang, Ph.D., **Associate Professor** Kaohsiung Medical University College of Medicine, Taiwan Chun-Chun Hsu. Ph.D. **Associate Professor** Taipei Medical University Shih-Hsing Yang, Ph.D., **Associate Professor** Fu Jen Catholic University, Taiwan Chin-Jung Liu, Ph.D., Associate Professor China Medical University

China Medical University Hospital, Taichung, Taiwan

Section of Tuberculosis and Lung Diseases

Jann-Yuan Wang, M.D., Professor National Taiwan University Hospital, Taiwan Chen-Yuan Chiang, M.D., Associate Professor Taipei Municipal Wanfang Hospital, Taiwan Ming-Chi Yu, M.D., Professor Taipei Municipal Wanfang Hospital, Taiwan Yi-Wen Huang, M.D., Professor Changhua Hospital, Ministry of Health & Welfare, Taiwan

Wei-Juin Su, M.D., Professor Taipei Veterans General Hospital, Taiwan

Section of Sleep Medicine

Li-Ang Lee, M.D., **Associate Professor** Linkou Chang Gung Memorial Hospital, Taiwan Pei-Lin Lee, M.D., Assistant Professor National Taiwan University Hospital, Taiwan Hsin-Chien Lee, M.D., **Associate Professor** Taipei Medical University-Shuang-Ho Hospital, Taiwan Kun-Ta Chou, M.D., **Associate Professor** Taipei Veterans General Hospital, Taiwan Li-Pang Chuang, M.D., **Assistant Professor** Linkou Chang Gung Memorial Hospital, Taiwan International Editorial Board

Charles L. Daley, M.D., Professor National Jewish Health Center, Colorado, USA

Chi-Chiu Leung, MBBS, FFPH, FCCP, Professor

Stanley Ho Centre for Emerging Infectious Diseases, Hong Kong, China

Daniel D. Rowley, MSc, RRT-ACCS, RRT-NPS, RPFT, FAARC

University of Virginia Medical Center, Charlottesville, Virginia, U.S.A.

Fang Han, M.D., Professor Peking University People's Hospital Beijing, China Liang Xu, MD.

Director of Wuhan Wuchang Hospital Professor of Wuhan University of Science and Technology Wuhan, China

J. Brady Scott, Ph.D., RRT-ACCS, AE-C, FAARC, FCCP, Professor Rush University, Chicago, Illinois. USA Kazuhiro Ito, Ph.D., DVM, **Honorary Professor** Imperial College London, UK Kazuo Chin (HWA BOO JIN), M.D., Professor Graduate School of Medicine, Kyoto University Masaki Nakane, M.D., Ph.D., Professor Yamagata University Hospital, Japan Naricha Chirakalwasan, M.D., FAASM, FAPSR, Associate Professor Faculty of Medicine, Chulalongkorn University,

Petros C. Karakousis, M.D., Professor The Johns Hopkins University School of Medicine, USA

Thailand

Thoracic Medicine

The Official Journal of Taiwan Society of Pulmonary and Critical Care Medicine Taiwan Society for Respiratory Therapy Taiwan Society of Sleep Medicine Taiwan Society of Tuberculosis and Lung Diseases

Volume 39 Number 3

September 2024

CONTENTS

Orginial Articles

Impact of DPP-4 Inhibitors on Survival of Patients with Non-Small Cell Lung Cancer – A Propensity Score-Matched Analysis
 Pang-Chieh Hung, Kuang-Tai Kuo, Tung-Yu Tiong, Yuan-Hung Wang, Wei-Ciao, Wu Lower Dose of First-Line Afatinib Treatment in Patients with EGFR Mutation-Positive Advanced Lung Adenocarcinoma: Real-World Data from a Tertiary Hospital in Taiwan
Case Reports
Successful Treatment with Entrectinib after Crizotinib-Induced Hepatitis in a ROS1 – Positive Advanced Lung Cancer Patient: A Case Report
Tocilizumab and Systemic Steroids in Severe COVID-19 with Acute Exacerbation of Idiopathic Pulmonary Fibrosis: A Case Report and Literature Review
Chung-Wen Huang, Chia-Min Chen, Ming-Ju Tsai, Tung-Chi Yeh, Wei-An Chang, Cheng-Hao Chuang, Chau-Chyun Sheu
Effective Management of <i>EGFR</i> L718Q Mutation Revealed by Liquid Biopsy Using 30 mg Afatinib after Osimertinib Treatment Failure
Nocardia farcinica Brain Abscess Preceded by Non-Resolving Pneumonia: A Case Report and literature Review
I-Yuan Chen, Chien-Wei Hsu, Wei-Cheng Hong, David-Lin Lee
Delayed Acquired Diaphragmatic Hernia after Penetrating Trauma, A Case Report and Review of the Literature
Hung-Hsiang Chao, Wei-Chang Huang, Chih-Hung Lin, Yi-Chun Hsiao
Osmotic Demyelination Syndrome Following Oral Sodium Phosphate Solution Administration for Colon Preparation: A Case Report and Literature Review
Post-COVID-19 Pulmonary Fibrosis: A Case Report and Literature Review
Diagnostic Lobectomy for Life-threatening Hemoptysis: A Rare Presentation of
Pulmonary Arteriovenous Malformation 267~270 Ruei-Lin Sun, Yi-Chen Yeh, Chung-Wei Chou 267
Spontaneous Hemopneumothorax Following Electronic Cigarette Use: A Case Report and Literature Review
Carbon Monoxide Poisoning Induces Myocardial Injury With ECG ST Elevation:
A Case Report and Literature Review
Pei-Yi Shen, Po-Hsin Lee, Tsai-Yun Lee, Yi-Wen Chen, Chun-Shih Chin
Malignant Pleural Mesothelioma in a Young Adult: A Case Report and Literature Review 281~291 Jin-Hao Xu, Chia-Yu Chiu, Jen-Hsien Lin, Wei-Yi Lee
Right Hydropneumothorax with Epigastric Pain: Primary Surgical Repair or Minimally Invasive Endoscope Management: A Case Report
Che-Hung Lin

Impact of DPP-4 Inhibitors on Survival of Patients with Non-Small Cell Lung Cancer – A Propensity Score-Matched Analysis

Pang-Chieh Hung¹, Kuang-Tai Kuo¹, Tung-Yu Tiong¹, Yuan-Hung Wang^{2,3}, *Wei-Ciao, Wu¹

Introduction: Diabetes mellitus (DM) and cancer coexist in 8-18% of individuals with DM. Dipeptidyl peptidase-4 inhibitor (DPP4i) is one of the hypoglycemic agents (OHA) that have been found to be beneficial with various cancer patients, either in vitro or in vivo. The aim of this study was to retrospectively examine overall survival (OS) with or without the usage of DPP4i in DM patients with non-small cell lung cancer.

Methods: This single-center, propensity score-matched, retrospective comparative study using electronic medical records evaluated DM patients with non-small cell lung adenocarcinoma between January 2011 and December 2019 at Shuang Ho Hospital, Taiwan. Patients were divided into Group 1, in which DPP4i was not taken with other OHA, and Group 2, in which DPP4i was taken combined with other OHA. We compared the OS between the 2 groups and tried to find some covariate that would influence OS in DM lung cancer patients.

Results: We enrolled 193 patients (150 in the non-DDP4i group (Group 1), and 43 in the DDP4i group (Group 2)); 86 patients in Group 1 and 43 patients in Group 2 were matched using propensity scores. In the matched cohorts, patients in the non-DDP4i group had poorer OS than those in the non-DPP4i group, although without statistical significance; for 1-year, 2-year and 5-year OS, the hazard ratios were 1.37 (P = 0.304; 95% CI 0.753-2.479), 1.37 (P = 0.2; 95% CI 0.848-2.207) and 1.32 (P = 0.17; 95% CI: 0.890-1.946), respectively.

Conclusion: Dipeptidyl peptidase IV inhibitor (DPP4i) may have a benefit for OS in NSCLC patients with comorbidity of DM, although there was no significant difference due to the sample size. Among the DM lung cancer patients, female sex would be a better prognostic factor for OS. (*Thorac Med 2024; 39: 198-207*)

Key words: DPP4i, diabetes mellitus, non-small cell lung cancer

¹Division of Thoracic Surgery, Department of Surgery, Shuang Ho Hospital, Taipei Medical University, ²Graduate Institute of Clinical Medicine, College of Medicine, Taipei Medical University, Taipei 11031, Taiwan. ³Department of Medical Research, Shuang Ho Hospital, Taipei Medical University, New Taipei City 23561, Taiwan Address reprint requests to: Dr. Wei-Ciao, Wu, No. 291, Zhongzheng Rd., Zhonghe Dist., New Taipei City

Lower Dose of First-Line Afatinib Treatment in Patients with EGFR Mutation-Positive Advanced Lung Adenocarcinoma: Real-World Data from a Tertiary Hospital in Taiwan

Wei-Cheng Hong¹, Min-Hsi Lin¹, Chiu-Fan Chen¹, Kuo-An Chu¹, Chun-Hsiang Hsu¹

Introduction: Afatinib has favorable response rates and progression-free survival in lung cancer patients with epidermal growth factor receptor (EGFR) mutations. However, dose reduction is common due to severe side effects.

Methods: We enrolled patients with EGFR mutation-positive advanced lung adenocarcinoma from 1 January 2015 to 31 December 2019, and retrospectively analyzed the efficacy of low-dose (LD) and standard-dose (SD) afatinib treatment. Patients initially started with either 30 mg or 40 mg; those that used 40 mg daily as a final dose were included in the SD group, while those using less than 40 mg daily were in the LD group. The patients received first-line afatinib until the occurrence of disease progression, death, or intolerable adverse events. The primary outcome was time-on-treatment (ToT) and overall survival (OS).

Results: A total of 129 lung cancer patients were enrolled and received afatinib treatment. Of these, 82 (63.6%) were on LD afatinib, and 47 (36.4%) were on SD afatinib. Patients who received LD afatinib treatment tended to be older (48% vs. 28%), were more likely to be female (61% vs. 26%), and had a low BMI (26% vs. 6.4%). The median ToT was 17.9 months in the LD group and 12.7 months in the SD group (HR: 1.28; 95% confidence interval (CI): 0.86-1.91, p =0.218). Median OS was 29.5 months in the LD group and 24.6 months in the SD group (HR: 1.21; 95% CI: 0.79-1.85, p =0.372).

Conclusion: The ToT and OS of LD afatinib patients was similar to that of SD afatinib patients. (Thorac Med 2024; 39: 208-218)

Key words: Lower-dose afatinib, lung adenocarcinoma, time-on-treatment, overall survival

¹Division of Chest Medicine, Kaohsiung Veterans General Hospital, Kaohsiung, Taiwan Address reprint requests to: Dr. Chun-Hsiang Hsu, Division of Chest Medicine, Kaohsiung Veterans General Hospital, No. 386 Dazhong First Rd., Zuoying Dist., Kaohsiung City 813414, Taiwan

Successful Treatment with Entrectinib after Crizotinib-Induced Hepatitis in a ROS1-Positive Advanced Lung Cancer Patient: A Case Report

You-Cyuan Liang¹, Shian-Chin Ko²

Lung cancer, a commonly occurring cancer, is responsible for the highest number of deaths in Taiwan, regardless of gender. Targeted therapy is more effective than chemotherapy in treating advanced pulmonary adenocarcinoma harboring mutant driver genes. Crizotinib is an oral small-molecule tyrosine kinase inhibitor that targets anaplastic lymphoma kinase, mesenchymal-epithelial transition factor, and c-Ros oncogene 1 receptor (ROS1) tyrosine kinase. The most common adverse effects with crizotinib use are visual disorders, gastrointestinal upset and dysgeusia. However, impaired liver function and elevated aminotransferase levels are not rare. We presented the case of a 73-year-old male who was diagnosed with ROS1-positive metastatic lung adenocarcinoma under crizotinib treatment, who suffered from poor appetite, gastric pain and fullness. Elevated serum aminotransferase and bilirubin levels were found. After excluding other causes of hepatitis, the diagnosis of crizotinib-induced liver toxicity was made. The offending drug was withdrawn and oral silymarin and intravenous glycyrrhizin were given. His liver function recovered after 6 weeks, and another targeting ROS1 drug, entrectinib, was prescribed uneventfully. Due to the potential for elevated aminotransferase levels and the development of hepatitis during crizotinib treatment, we recommend close monitoring of liver function while using crizotinib. (Thorac Med 2024; 39: 219-227)

Key words: entrectinib, crizotinib, hepatitis, ROS1, lung cancer.

¹Division of Chest Medicine, Department of Internal Medicine, Chi Mei Medical Center, Tainan, Taiwan; ²Palliative and Hospice Care Center, Chi Mei Medical Center, Tainan, Taiwan

Address reprint requests to: Dr. Shian-Chin Ko, No.901, Zhonghua Rd. Yongkang Dist., Tainan City 71004, Taiwan (R.O.C.)

Tocilizumab and Systemic Steroids in Severe COVID-19 with Acute Exacerbation of Idiopathic Pulmonary Fibrosis: A Case Report and Literature Review

Chung-Wen Huang¹, Chia-Min Chen¹, Ming-Ju Tsai^{1,3}, Tung-Chi Yeh¹ Wei-An Chang^{1,3}, Cheng-Hao Chuang^{1,2}, Chau-Chyun Sheu^{1,3}

Tocilizumab, a potent interleukin-6 (IL-6) receptor antagonist, has demonstrated a survival benefit against severe COVID-19 in clinical trials. However, the safety and efficacy of its use in populations with multiple comorbidities are unknown. Here, we report a challenging case with acute exacerbation of idiopathic pulmonary fibrosis (AE-IPF) triggered by SARS-CoV-2 infection, which is the first ever presented. AE-IPF is commonly triggered by pulmonary infection, and results in a poor prognosis with limited treatment options. Superimposed SARS-CoV-2 infection may further complicate the management and outcome. Hesitation about the prescription of tocilizumab was resolved through comprehensive multidisciplinary discussions in our interstitial lung disease board. The rationale of tocilizumab prescription is based on flourishing data on the role of IL-6 in AE-IPF, and the potential benefit of fibroblast suppression in both in vivo and in vitro studies. Successful management with much improved oxygenation and pulmonary infiltration is documented and further supports the use of tocilizumab in such a complex situation. Since there is a scarcity of effective treatments for AE-IPF, investigations on the role of IL-6 antagonist in the management of AE-IPF are needed. *(Thorac Med 2024; 39: 228-233)*

Key words: AE-IPF, COVID-19, tocilizumab, IL-6, case report.

¹Division of Pulmonary and Critical Care Medicine, Department of Internal Medicine, Kaohsiung Medical University Hospital, Kaohsiung Medical University, Kaohsiung, Taiwan, ²Graduate Institute of Medicine, College of Medicine, Kaohsiung Medical University, Kaohsiung, Taiwan, ³Department of Internal Medicine, School of Medicine, College of Medicine, Kaohsiung Medical University, Kaohsiung, Taiwan

Address reprint requests to: Dr. Cheng-Hao Chuang, Division of Pulmonary and Critical Care Medicine Department of Internal Medicine Kaohsiung Medical University Hospital Kaohsiung Medical University No. 100, Tzyou First Road, Kaohsiung City, Taiwan

Effective Management of *EGFR* L718Q Mutation Revealed by Liquid Biopsy Using 30 mg Afatinib after Osimertinib Treatment Failure

Sheng-Bin Fan¹, Chih-Jen Yang^{1,2}

Developing resistance to tyrosine kinase inhibitors poses a significant challenge in treating *EGFR*-mutated non-small cell lung cancer. One known cause of resistance to osimertinib is the *EGFR* L718Q mutation, which interferes with the drug's binding efficacy and consequently leads to resistance. We reported an 81-year-old female patient who was diagnosed with adenocarcinoma in the left lower lung, exhibiting distant metastasis and an *EGFR* L858R mutation. Treatment with osimertinib led to a 25-month progression-free period before the disease progressed with an enlarged liver metastatic tumor. Although the tissue biopsy yielded inadequate samples, a liquid biopsy identified an *EGFR* L718Q mutation. This discovery led to the patient being switched to 30 mg of afatinib. Remarkable shrinkage in liver metastases was observed after 5 months of afatinib treatment, without notable adverse reactions. Presently, the patient continues to exhibit stable disease status during ongoing follow-up. *(Thorac Med 2024; 39: 234-240)*

Key words: afatinib, osimertinib, EGFR L718Q mutation, non-small cell lung cancer

¹Division of Pulmonary and Critical Care Medicine, Department of Internal Medicine, Kaohsiung Medical University Hospital, Kaohsiung Medical University, Kaohsiung, Taiwan, ²School of Post-Baccalaureate Medicine, College of Medicine, Kaohsiung Medical University, Kaohsiung, Taiwan

Address reprint requests to: Dr. Chih-Jen Yang, Division of Pulmonary and Critical Care Medicine Department of Internal Medicine Kaohsiung Medical University Hospital Kaohsiung Medical University No. 100, Tzyou First Road, Kaohsiung City, Taiwan

Nocardia farcinica Brain Abscess Preceded by Non-Resolving Pneumonia: A Case Report and literature Review

I-Yuan Chen¹, Chien-Wei Hsu^{1,2*}, Wei-Cheng Hong¹, David-Lin Lee^{1,2}

Nocardia spp. are considered to be opportunistic pathogens. Pulmonary nocardiosis is the most common clinical presentation of infection, and primary infection can lead to hematogenous spread to multiple organs. The relatively slow growth on culture media and the difficulties in recognizing colony morphology result in difficulties in laboratory diagnosis, leading to delayed diagnosis. Currently, there is no universal consensus regarding the initial choice of antibiotics for nocardiosis, although trimethoprim-sulfamethoxazole remains the mainstay of a primary treatment regimen. Treatment for pulmonary nocardiosis requires at least 6 months, while central nervous system (CNS) involvement necessitates treatment for at least for 12 months. If CNS nocardiosis fails to respond to medical therapy, surgical intervention is required. Here, we report a case of brain abscess caused by *Nocardia farcinica*, which was preceded by non-resolving pneumonia for almost 5 months. Significant regression of the pneumonia patch was observed after initiating antibiotic treatment for nocardiosis. (*Thorac Med 2024; 39: 241-248*)

Key words: Nocardia farcinica, nocardiosis, brain abscess

¹Division of Pulmonary Medicine, Kaohsiung Veterans General Hospital, ²School of Medicine, National Yang-Ming Chiao-Tung University, Taipei, Taiwan

Address reprint requests to: Dr. Chien-Wei Hsu, Division of Pulmonary Medicine, Kaohsiung Veterans General Hospital No. 386, Dazhong 1st Rd., Zuoying Dist., Kaohsiung City 813, Taiwan (R.O.C.)

Delayed Acquired Diaphragmatic Hernia after Penetrating Trauma, A Case Report and Review of the Literature

Hung-Hsiang Chao¹, Wei-Chang Huang^{2, 3, 4}, Chih-Hung Lin⁵, Yi-Chun Hsiao²

Acquired diaphragmatic hernia is a rare complication following major traumas. The insidious nature and symptoms of the disease make it difficult to diagnose. We present the case of a patient with traumatic diaphragmatic hernia that was diagnosed 16 months after a knife stabbing. The patient underwent video-assisted thoracoscopic surgery, and there was no recurrence during the follow-up period. Our case may highlight the possibility of managing a delayed diaphragmatic hernia via minimally-invasive thoracoscopic surgery in selected patients. We also reviewed recent literature on traumatic diaphragmatic hernia. *(Thorac Med 2024; 39: 249-255)*

Key words: traumatic diaphragmatic hernia, video-assisted thoracic surgery

¹Department of Internal Medicine, Taichung Veterans General Hospital, Taichung, Taiwan. ²Division of Chest Medicine, Department of Internal Medicine, Taichung Veterans General Hospital, Taichung, Taiwan. ³Department of Post-Baccalaureate Medicine, College of Medicine, National Chung Hsing University, Taichung, Taiwan. ⁴School of Medicine, Chung Shan Medical University, Taichung, Taiwan. ⁵Division of Thoracic Surgery, Department of Surgery, Taichung Veterans General Hospital, Taichung, Taiwan

Address reprint requests to: Dr. Yi-Chun Hsiao, Division of Chest Medicine, Department of Internal Medicine, Taichung Veterans General Hospital, No.1650, Sect. 4, Taiwan Blvd., Taichung, 407 Taiwan

Osmotic Demyelination Syndrome Following Oral Sodium Phosphate Solution Administration for Colon Preparation: A Case Report and Literature Review

Hsiu-Li Wu¹, Chen-Chun Lin²

Osmotic demyelination syndrome (ODS) is a rare neurological disorder characterized by non-inflammatory demyelination of the pons. Etiological factors for ODS include rapid correction of hyponatremia, alcoholism, hypertonic or hypotonic syndrome, acquired immunodeficiency syndrome, liver transplantation, refeeding syndrome, and electrolyte imbalances. In this report, we present the case of an elderly individual who fell into a coma following ingestion of 90 ml of oral sodium phosphate solution for colon preparation prior to colonoscopy. Brain magnetic resonance imaging and laboratory data analysis confirmed the diagnosis of ODS, with hyperphosphatemia identified as a contributing factor. A comprehensive literature review was conducted to explore the underlying mechanisms and risk factors for ODS. (*Thorac Med 2024; 39: 256-261*)

Key words: central pontine myelinolysis, osmotic demyelination syndrome, hyperphosphatemia

¹Department of Nursing, Shin Kong Wu Ho-Su Memorial Hospital, Taiwan. ²Division of Pulmonary Medicine, Department of Internal Medicine, Shin Kong Wu Ho-Su Memorial Hospital, Taiwan Address reprint requests to: Dr. Chen-Chun Lin, No. 95, Wen-Chang Rd., Shih-Lin, Taipei, Taiwan

Post-COVID-19 Pulmonary Fibrosis: A Case Report and Literature Review

Yung-Hsuan Wang¹, Chih-Bin Lin^{1,2}

Severe acute respiratory syndrome coronavirus 2 (SARS-CoV-2) became a global pandemic in December 2019. Pulmonary fibrosis is one of the major long-term complications in patients with coronavirus-induced disease 2019 (COVID-19). There have been some ongoing clinical trials of therapies for post-COVID-19 pulmonary fibrosis. Anti-fibrotic agents such as pirfenidone and nintedanib might be potential treatment options. We reported the case of a patient with COVID-19 that developed severe pulmonary fibrosis and restrictive lung disease. Improvement of pulmonary fibrosis and lung function were noted after pirfenidone was prescribed. (*Thorac Med 2024; 39: 262-266*)

Key words: SARS-CoV-2, COVID-19, pulmonary fibrosis, pirfenidone

¹Division of Chest Medicine, Department of Internal Medicine, Hualien Tzu Chi Hospital, Buddhist Tzu Chi Medical Foundation, Hualien, Taiwan. ²Buddhist Tzu Chi Medical Foundation and Tzu Chi University. Address reprint requests to: Dr. Yung-Hsuan Wang, Division of Chest Medicine, Hualien Tzu Chi Hospital, Buddhist Tzu Chi Medical Foundation, Hualien 97004, Taiwan

Diagnostic Lobectomy for Life-threatening Hemoptysis: A Rare Presentation of Pulmonary Arteriovenous Malformation

Ruei-Lin Sun^{1,2}, Yi-Chen Yeh^{2,3}, Chung-Wei Chou^{1,2*}

A 61-year-old man presented with fever, dyspnea, and blood-streaked sputum for 1 day, and his condition rapidly progressed to massive hemoptysis and respiratory failure on the second day of his stay. Chest computed tomography (CT) revealed predominant consolidation of the left lung without evidence of contrast extravasation. Bronchoscopy revealed blood clots extending from the left main bronchus to the left upper lung (LUL), resulting in total occlusion of the LUL without detectable sources of bleeding. Tests for microbial infection and vasculitis antibodies were negative. The patient underwent a lobectomy of the LUL supported by venovenous extracorporeal membrane oxygenation. Histopathological examination of the resected lung tissue confirmed pulmonary arteriovenous malformation (PAVM). This case report highlights a rare instance of near-fatal recurrent hemoptysis due to PAVM without classic CT findings and diagnosed after surgical intervention. *(Thorac Med 2024; 39: 267-270)*

Key words: hemoptysis, pulmonary arteriovenous malformation

¹Department of Chest Medicine, Taipei Veterans General Hospital, Taipei, Taiwan. ²School of Medicine, National Yang Ming Chiao Tung University, Taipei, Taiwan. ³Department of Pathology and Laboratory Medicine, Taipei Veterans General Hospital, 11 Taipei, Taiwan.

Address reprint requests to: Dr. Chung-Wei Chou, Department of Chest Medicine, Taipei Veterans General Hospital No. 201, Sec. 2, Shih-Pai Rd., Taipei, Taiwan.

Spontaneous Hemopneumothorax Following Electronic Cigarette Use: A Case Report and Literature Review

Wei-Hsiang Feng¹, Yuan-Ming Tsai¹

Spontaneous pneumothorax, characterized by the accumulation of air in the chest leading to lung collapse, is a known condition. Spontaneous hemopneumothorax (SHP), a less common subtype, historically affects approximately 0.5–11.6% of patients with spontaneous pneumothorax, often involving more than 400 mL of blood within the pleural space. While cigarette smoking is a well-established risk factor for spontaneous pneumothorax, the contribution of electronic cigarettes (e-cigarettes or vaping) use to the development of SHP remains poorly understood. Herein, we present the case of a patient with life-threatening SHP possibly triggered by the inhalation of substances present in e-cigarette aerosol. *(Thorac Med 2024; 39: 271-274)*

Key words: electronic cigarette, vaping, spontaneous hemopneumothorax, foreign body giant cell

¹Division of Thoracic Surgery, Department of Surgery, Tri-Service General Hospital, National Defense Medical Center, Taipei, Taiwan

Address reprint requests to: Dr. Yuan-Ming Tsai, Division of Thoracic Surgery, Department of Surgery, Tri-Service General Hospital, National Defense Medical Center, Taipei, Taiwan.

Carbon Monoxide Poisoning Induces Myocardial Injury With ECG ST Elevation: A Case Report and Literature Review

Pei-Yi Shen¹, Po-Hsin Lee^{1,2,3,4,5#}, Tsai-Yun Lee^{1,5}, Yi-Wen Chen^{1,5}, Chun-Shih Chin^{1,5}

In patients with carbon monoxide (CO) poisoning, tailored evaluation is needed due to the high likelihood of symptoms overlapping with myocardial infarction. Here, we reported a 58-year-old man who presented to the emergency room after smoke inhalation. His complaints were shortness of breath, hoarseness, sore throat, dizziness, and general weakness. Laboratory results showed elevated cardiac enzymes, metabolic acidosis and elevated serum carboxyhemoglobin. CO poisoning was diagnosed accordingly. Electrocardiography (ECG) revealed atypical territories involvement with II, III, aVF, and V2-V5 ST elevation. His coronary angiography, however, showed patent coronary arteries. It is difficult to distinguish myocardial injury caused by CO poisoning from true acute myocardial infarction. Ischemic patterns in atypical territories on an ECG can offer a crucial clue in this differentiation. However, angiography and revascularization should still be considered in patients with highly suspected acute myocardial infarction. (*Thorac Med 2024; 39: 275-280*)

Key words: Carbon monoxide poisoning, CO poisoning-related cardiac injury, myocardial injury, myocardial injury with ST elevation

¹Division of Chest Medicine, Department of Internal Medicine, Taichung Veterans General Hospital, Taichung, Taiwan. ²College of Medicine, National Yang Ming Chiao Tung University, Taipei, Taiwan. ³Doctoral Program in Translational Medicine, National Chung Hsing University. ⁴Rong Hsing Translational Medicine Research Center, National Chung Hsing University. ⁵Division of Pulmonary and Critical Care Medicine, and Hyperbaric Oxygen Therapy Center, Department of Internal Medicine, Taichung Veterans General Hospital, Taichung, Taiwan Address reprint requests to: Dr. Po-Hsin Lee, Division of Chest Medicine, Department of Internal Medicine, Taichung Veterans General Hospital, No.1650, Sect. 4, Taiwan Boulevard, Taichung 407, Taiwan.

Malignant Pleural Mesothelioma in a Young Adult: A Case Report and Literature Review

Jin-Hao Xu¹, Chia-Yu Chiu², Jen-Hsien Lin¹, Wei-Yi Lee³

Classic malignant pleural mesothelioma (MPM) is typically diagnosed in patients >70 years old. Here, we presented a case of MPM diagnosed at age 30, with asbestos exposure 10 years previous. We also reviewed the published literature on MPM at age <40 (young MPM). Compared with the historical cohort, young MPM has a shorter latency period (15 vs. 32 years), less known asbestos exposure (38% vs. 80%), and more surgical opportunities (31% vs. 18%). Although asbestos has been gradually prohibited in developed countries, clinicians should be aware that MPM can still occur after short-term exposure to asbestos in young adults. *(Thorac Med 2024; 39: 281-291)*

Key words: asbestos exposure, asbestos inhalation, occupational exposure, brake linings, asbestos bans

¹Department of Internal Medicine, Kaohsiung Armed Forces General Hospital, Kaohsiung, Taiwan. ²Division of Public Health, Infectious Diseases, and Occupational Medicine, Department of Medicine, Mayo Clinic, Rochester, Minnesota, USA. ³Department of Surgery, Kaohsiung Armed Forces General Hospital, Kaohsiung, Taiwan. Address reprint requests to: Dr. Jin-Hao Xu, Department of Internal Medicine, Kaohsiung Armed Forces General Hospital, No.2, Zhongzheng 1st Rd., Lingya Dist., Kaohsiung City 80284, Taiwan.

Right Hydropneumothorax with Epigastric Pain: Primary Surgical Repair or Minimally Invasive Endoscope Management: A Case Report

Che-Hung Lin¹

Spontaneous esophageal perforation, also known as Boerhaave syndrome or effort rupture of the esophagus, is most lethal if treatment is delayed. Different perforation regions contribute to a variety of clinical symptoms and signs. The rarity and variability of the clinical signs of esophageal perforation may lead to a delay in diagnosis. According to a previous literature review, the mortality rate was significantly lower when a primary repair was performed within 24 hours after perforation. Here, we reported on the emergency surgical repair of a 40-year-old man diagnosed with Boerhaave syndrome with right epigastric pain and coffee-ground vomitus after meals. (*Thorac Med 2024; 39: 292-297*)

Key words: Boerhaave syndrome, spontaneous esophageal perforation, hydropneumothorax

¹Division of Thoracic Surgery, MacKay Memorial Hospital, Taipei, Taiwan Address reprint requests to: Dr. Che-Hung Lin, Division of Thoracic Surgery, MacKay Memorial Hospital, Taipei, Taiwan, Sec. 2, Zhongshan N. Rd., Zhongshan Dist., Taipei City 10